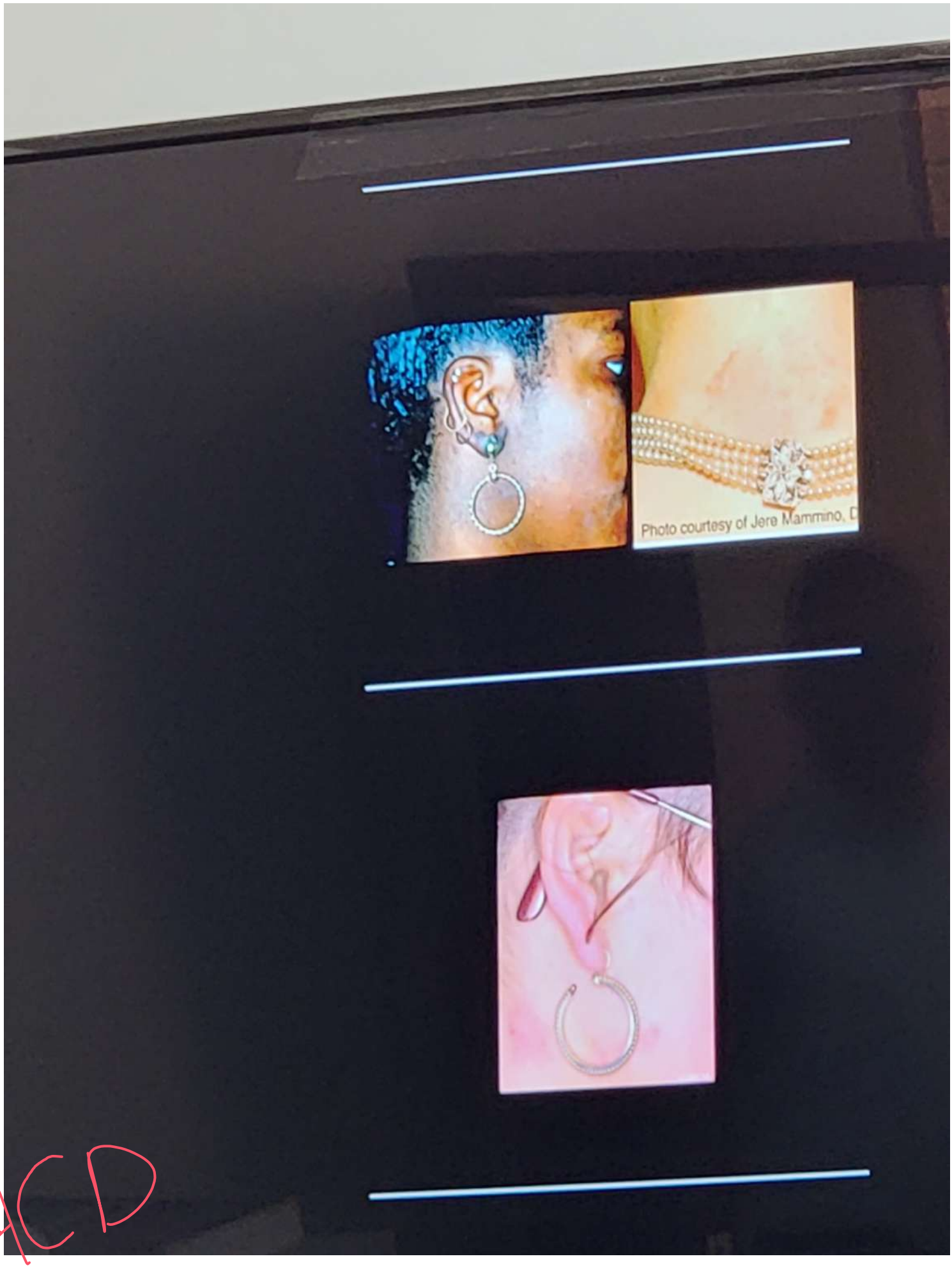

ACD

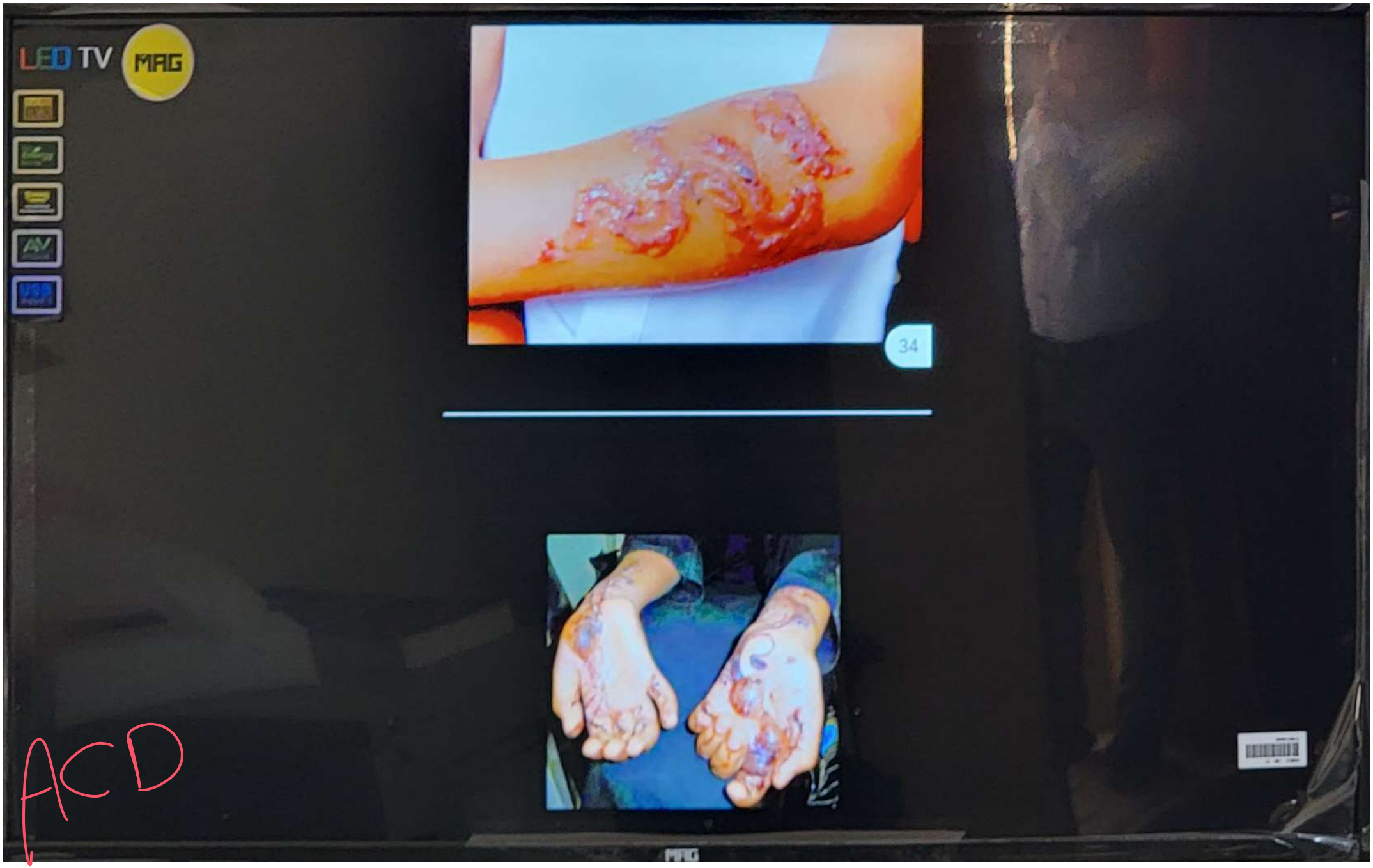
LED TV
MAG
34
ACD

Atopic. D

LED TV
MAG
AV
USB
The photo is decoding,please try again later...
Adobe Stock | #85997253
H.Z

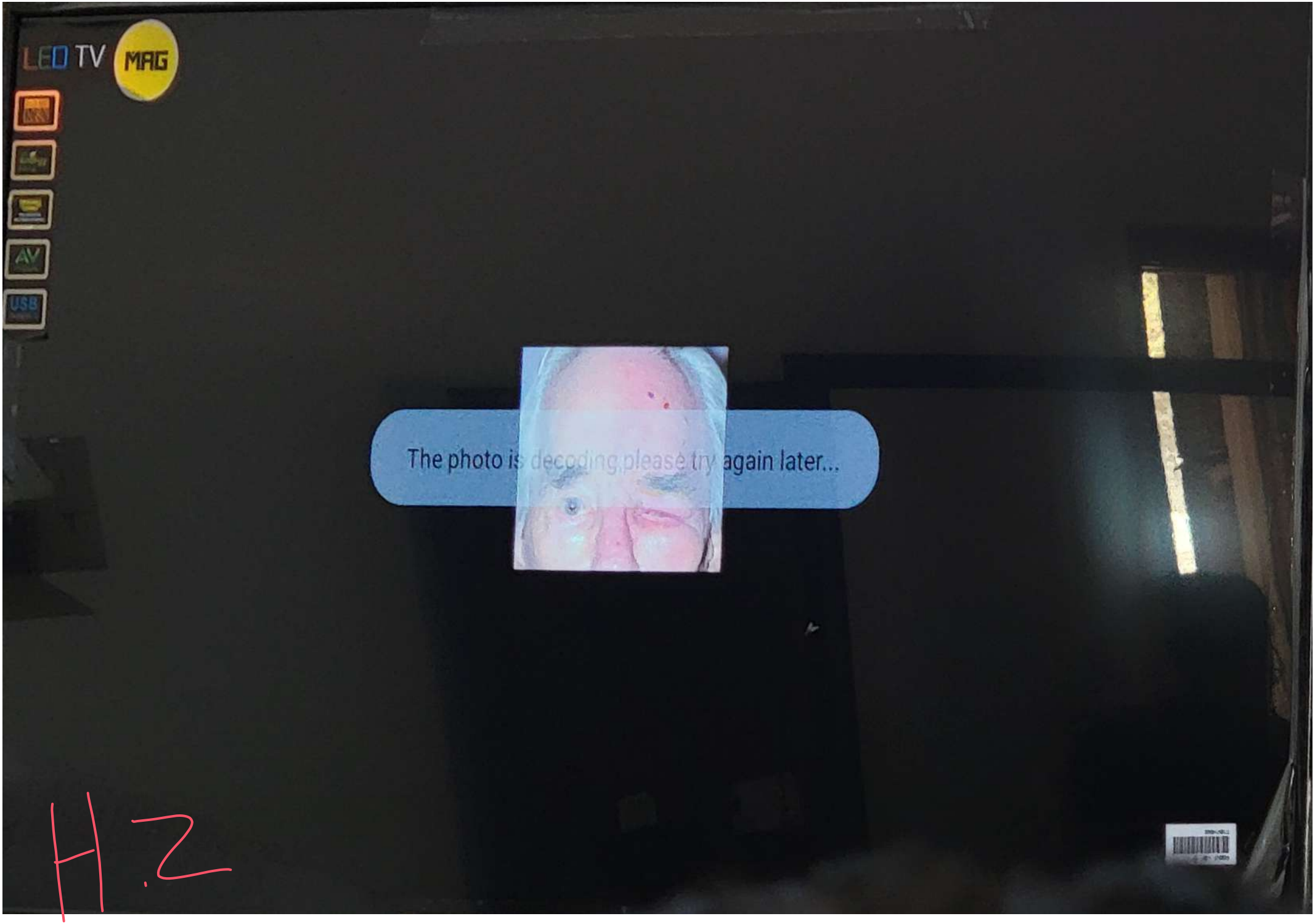
LED TV
MAG
AV
USB
The photo is decoding,please try again later...
H.2

LED TV
MAG
AV
USB
Virus

LED TV
MAG
herpis simplex
H.S.

LED TV
MAG
Folliculitis / Pustules

H.Z

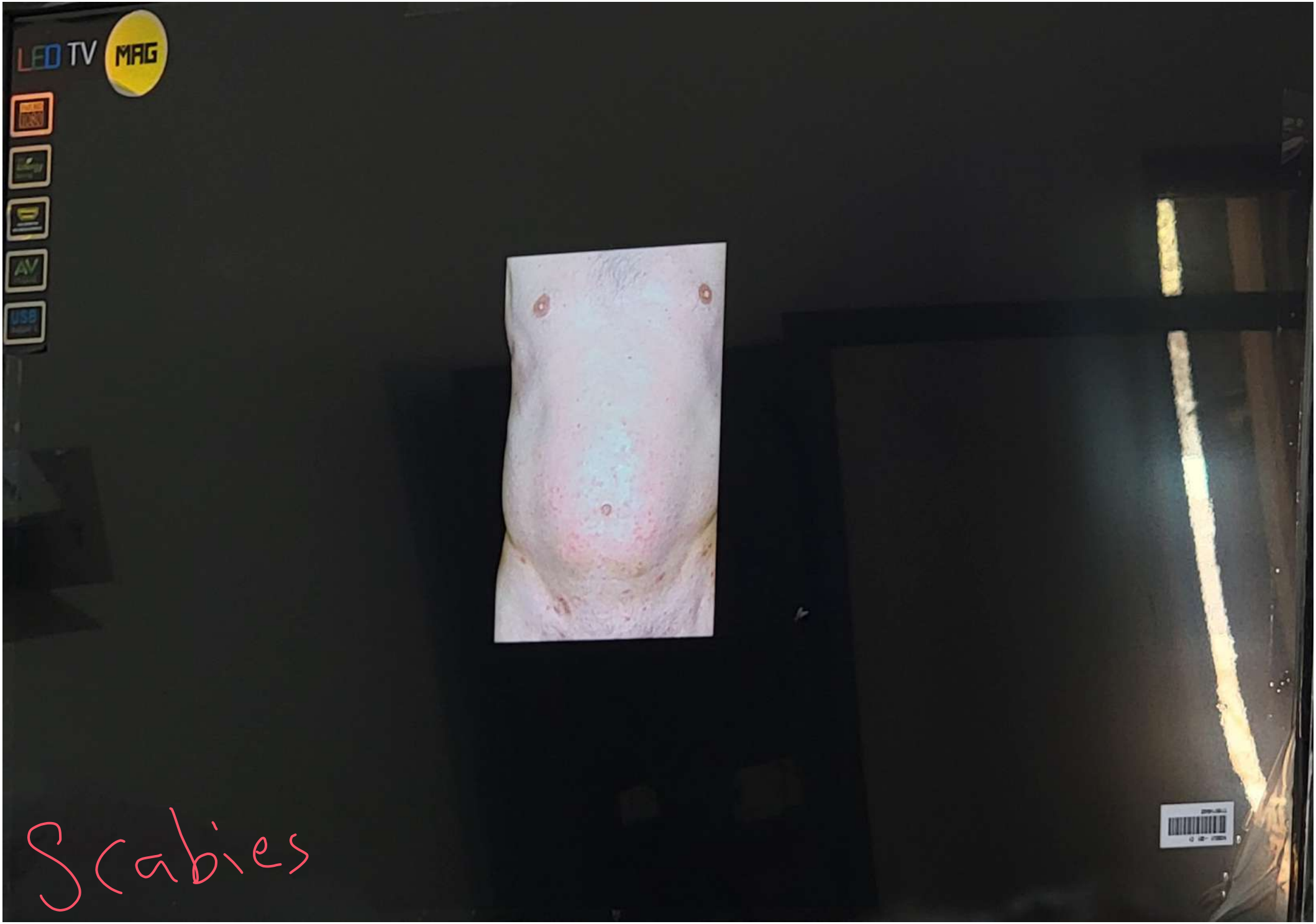
LED TV
MAG
AV
USB
Scabies

H.Z

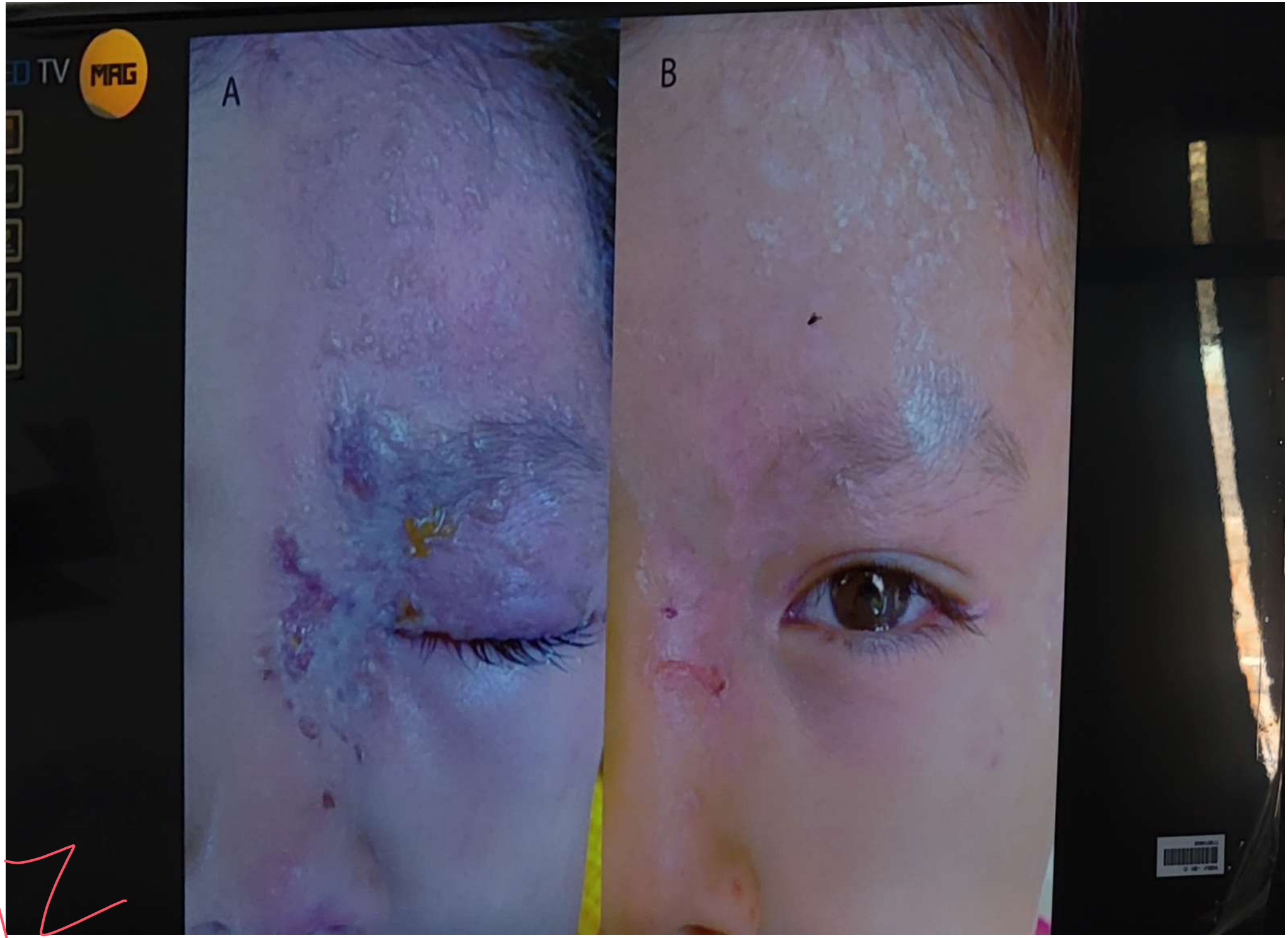
A
B

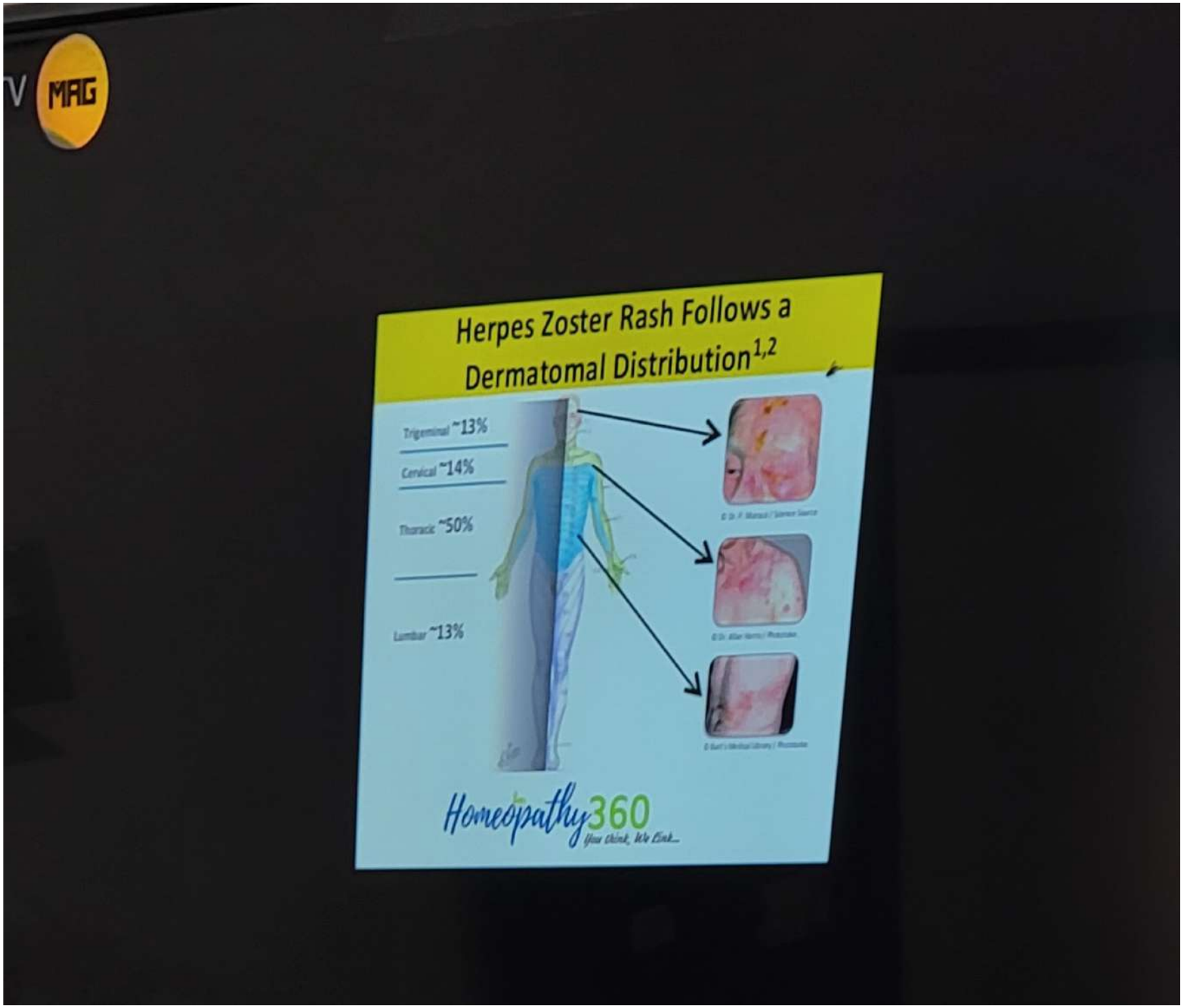
Herpes Zoster Rash Follows a Dermatomal Distribution[1,2]
Trigeminal ~13%
Cervical ~14%
Thoracic ~50%
Lumbar ~13%
Homeopathy360
You think, We Link...

less than 1cm

vesicle / Primary lesion

Scar
dry

Plaque / Psoriasis

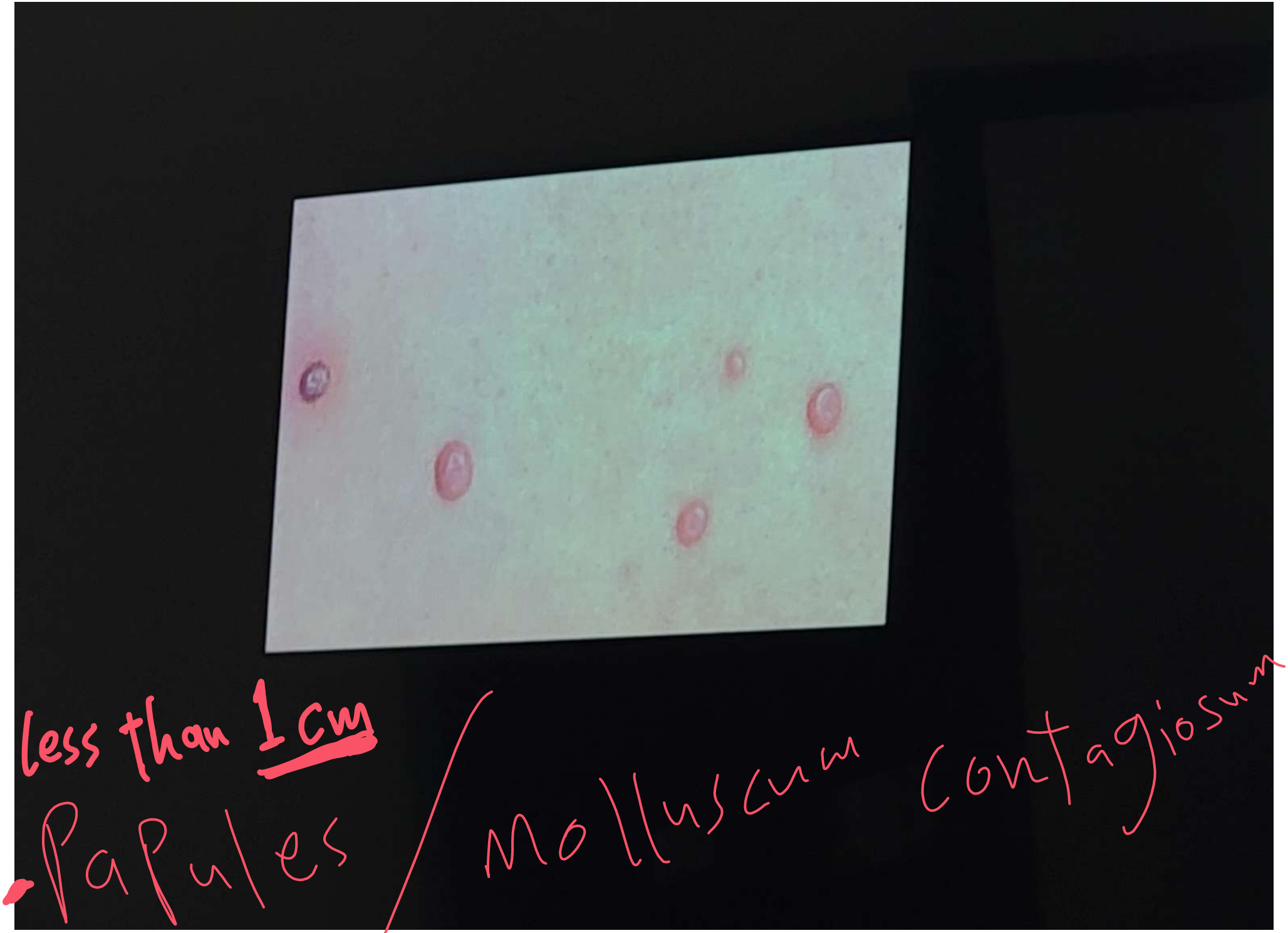
less than 1 cm
Papules
Molluscum Contagiosum

LED TV
MAG
Dermatology Oasis
Koebner phenomenon

AV
Crusts / 2ry lesion

- More than > 1 cm
Bulla

Warts = Verruca Valgaris

LED TV
MAG
AV
USB

TV
MAG
MAG

Scabies in infants

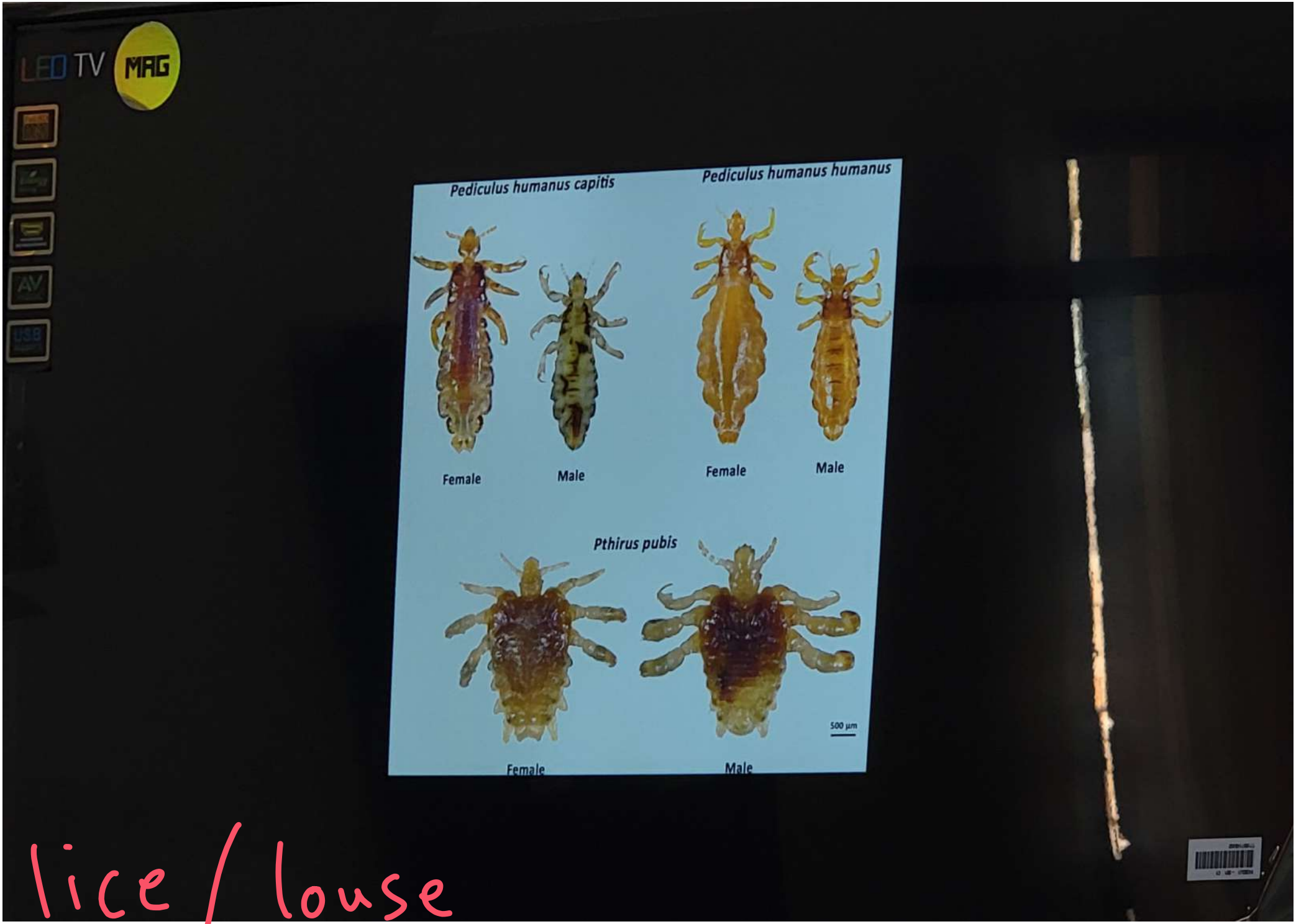
Pediculus humanus capitis
Pediculus humanus humanus
Female
Male
Female
Male
Pthirus pubis
500 µm
Female
Male

lice / louse

LED TV
MAG
AV
USB
5 Lichenoid Atlas PDF
1
Comment
Highlight
Draw
Text
Fill & Sign
More tools

LED TV
MAG
5 Lichenoid Atlas PDF 1
Comment
Highlight
Draw
Text
Fill & Sign
More tools
Lichen planus

LED TV
MRG
AV
USB
Lichenoid Atlas PDF
1
Comment
Highlight
Draw
Text
Fill & Sign
More tools

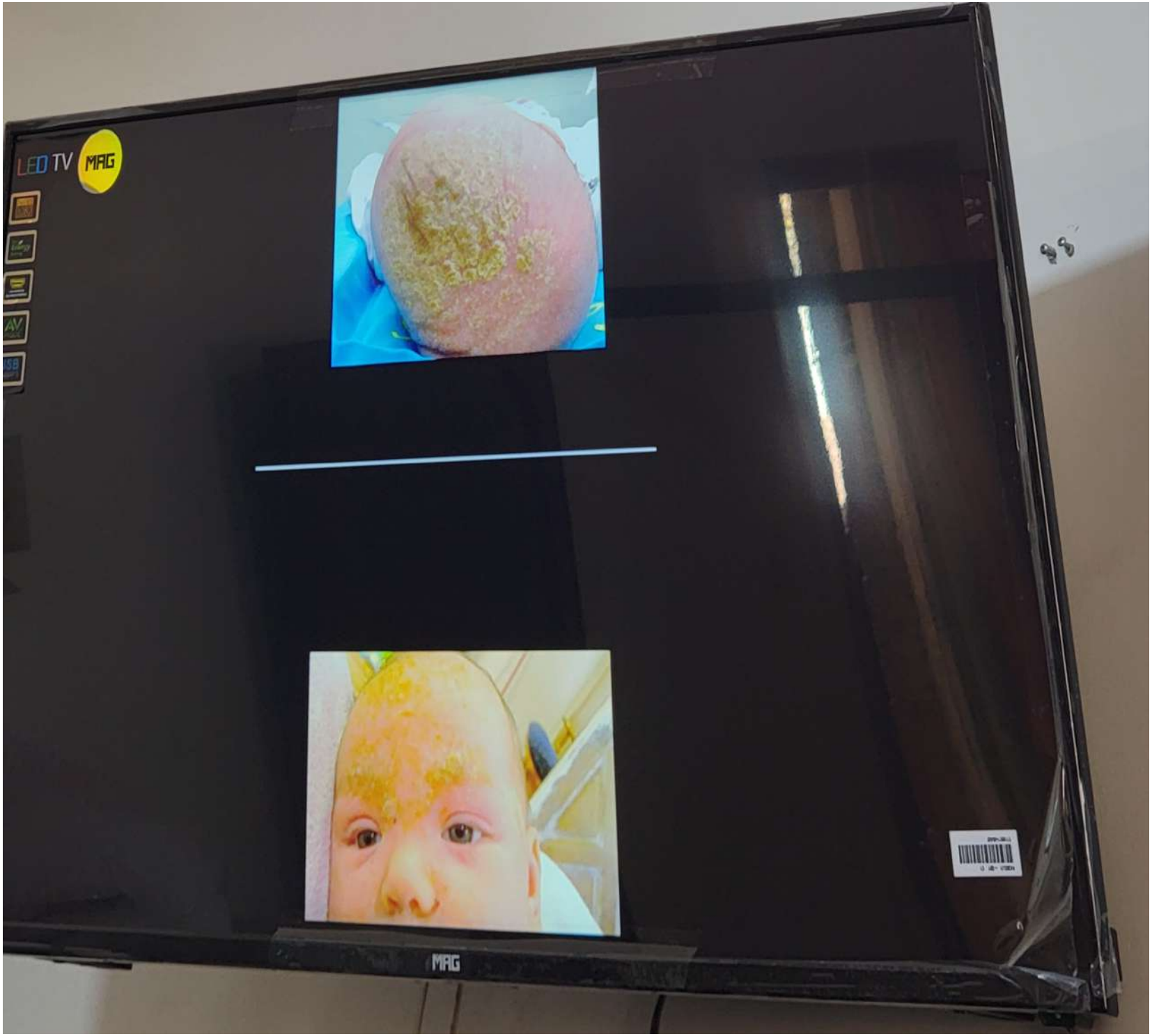
LED TV
MAG
MAG

LED TV MAG
AV
USB
MAG
Seborrheic dermatitis

Psoriasis
Seborrheic
dem

Seborrheic
dermatitis

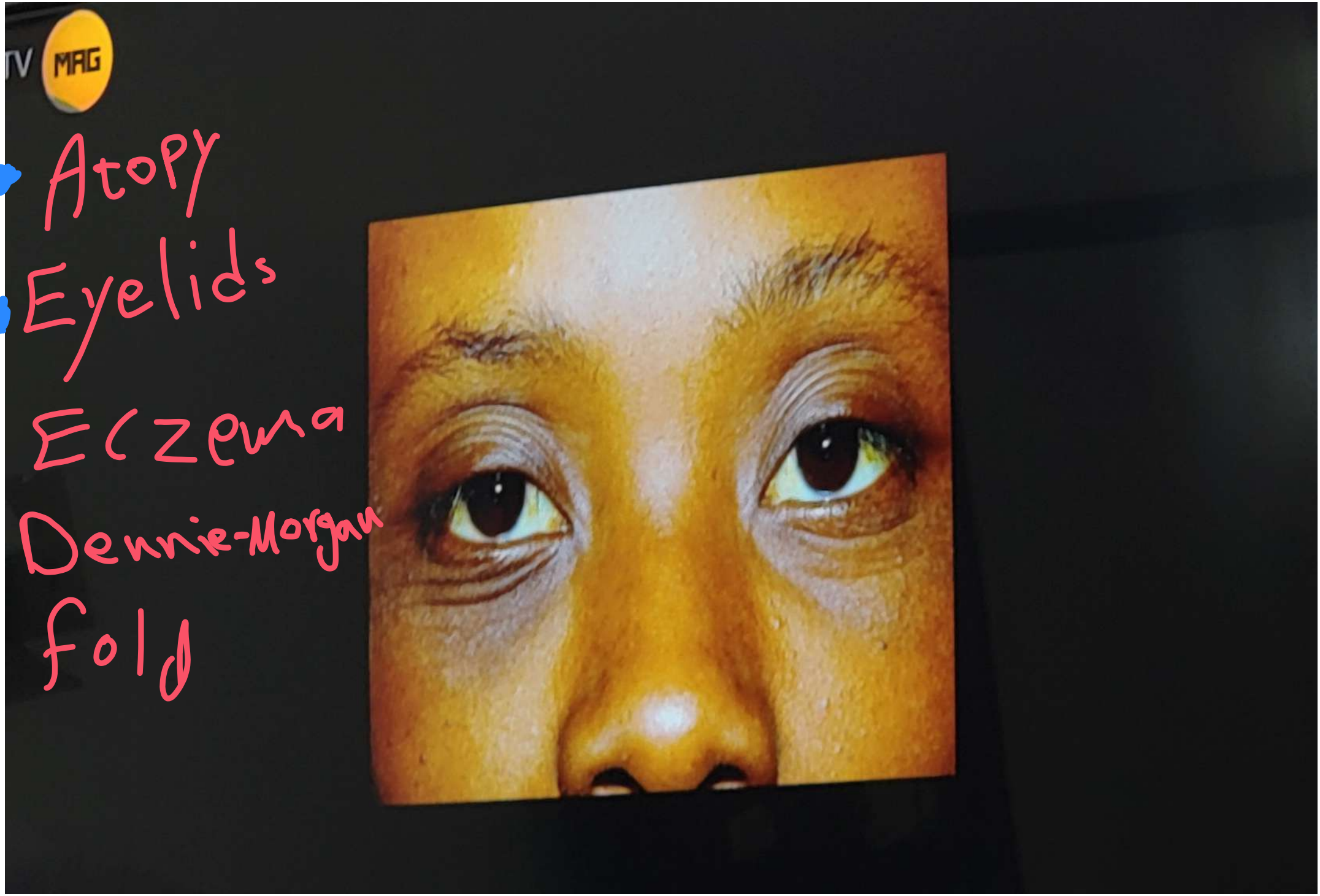
TV MAG
Atopy
Eyelids
Eczema
Dennie-Morgan
fold

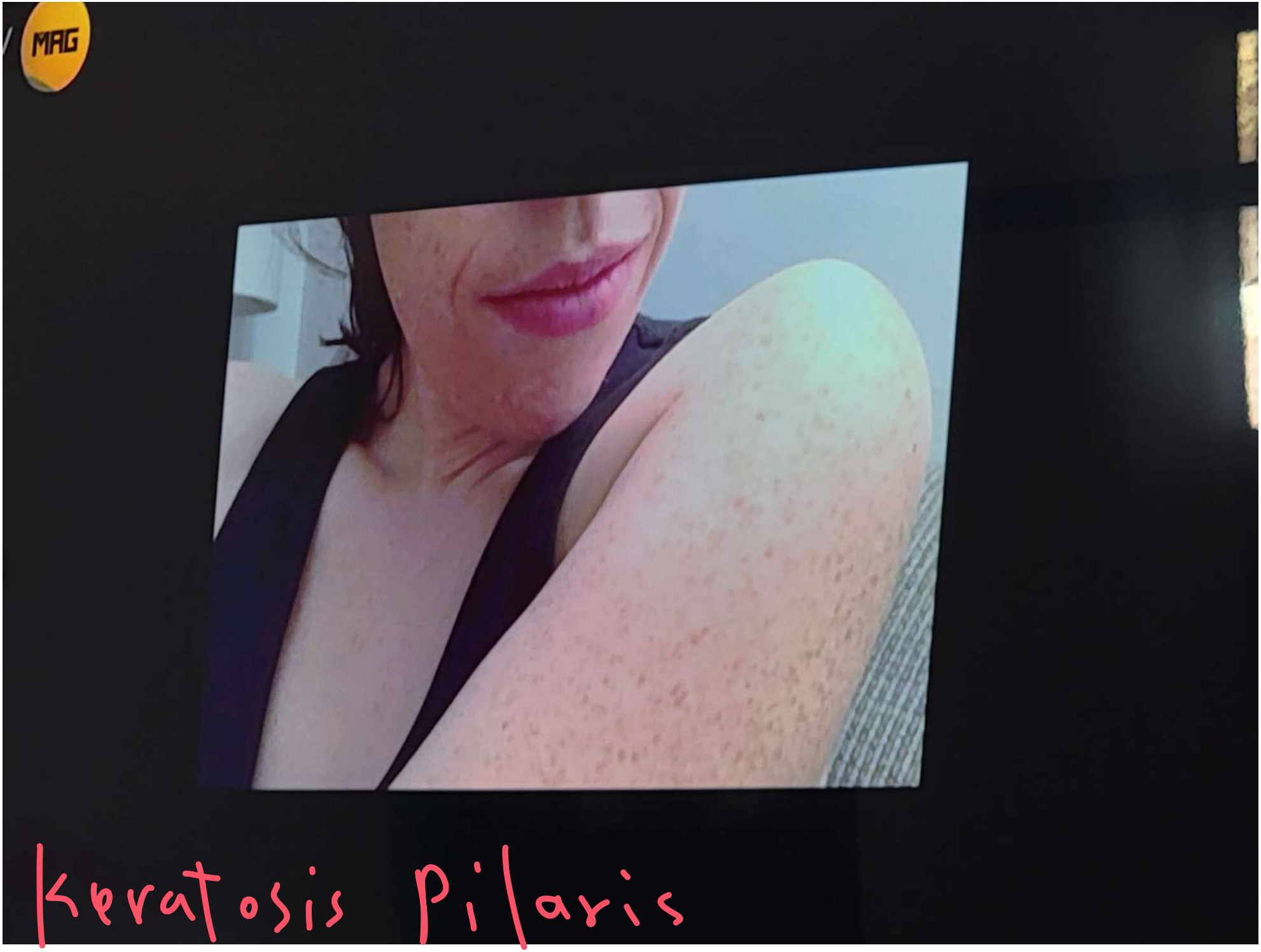
MAG
Keratosis Pilaris

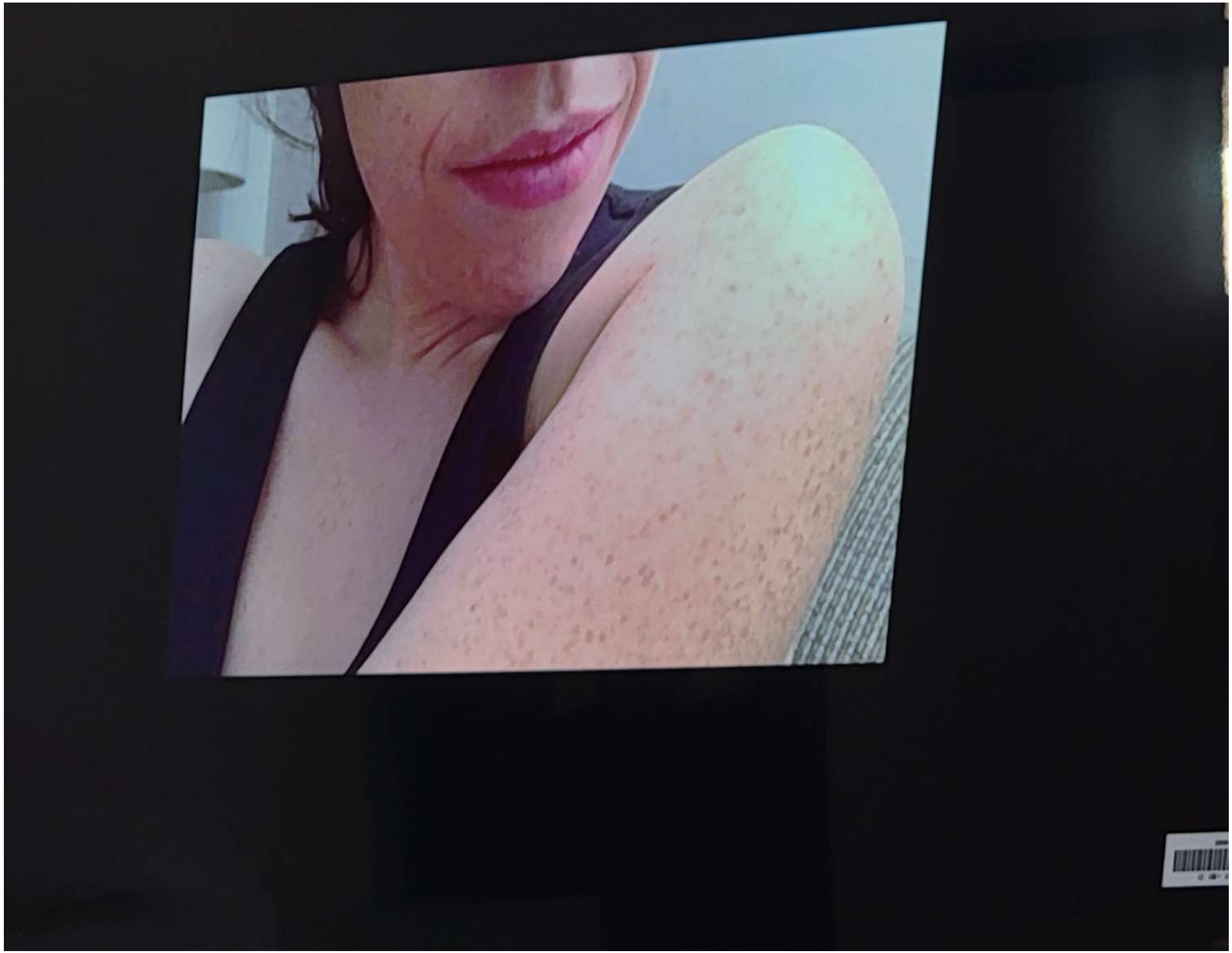

Keratosis Pilaris

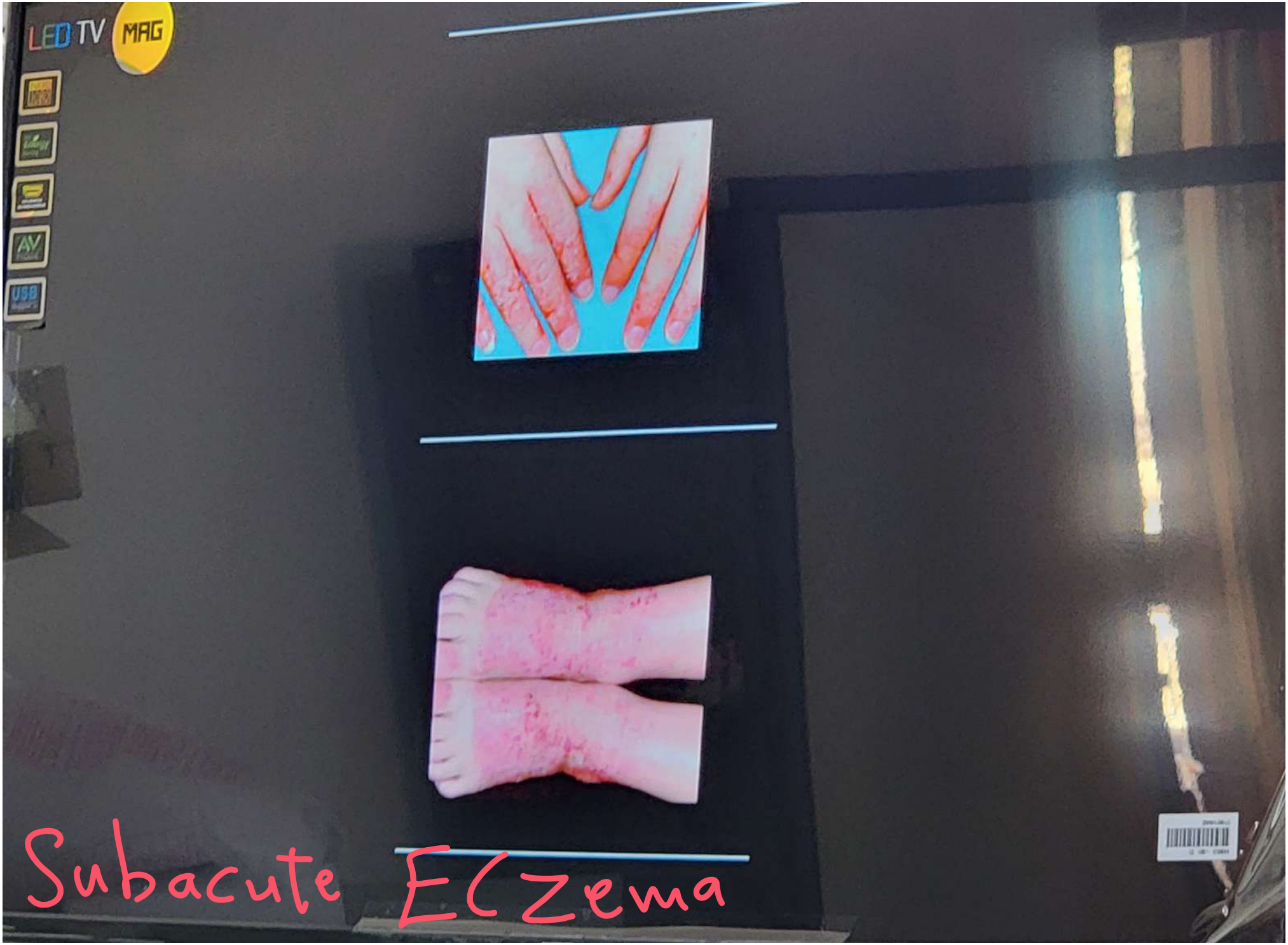
LED TV
MAG
AV
USB
Subacute Eczema

LED TV MAG
Subacute eczema

LED TV
MAG
Childhood Eczema
MAG

Fungi

Tinea Pedis

Atopic Dermatitis: Infantile stage 46

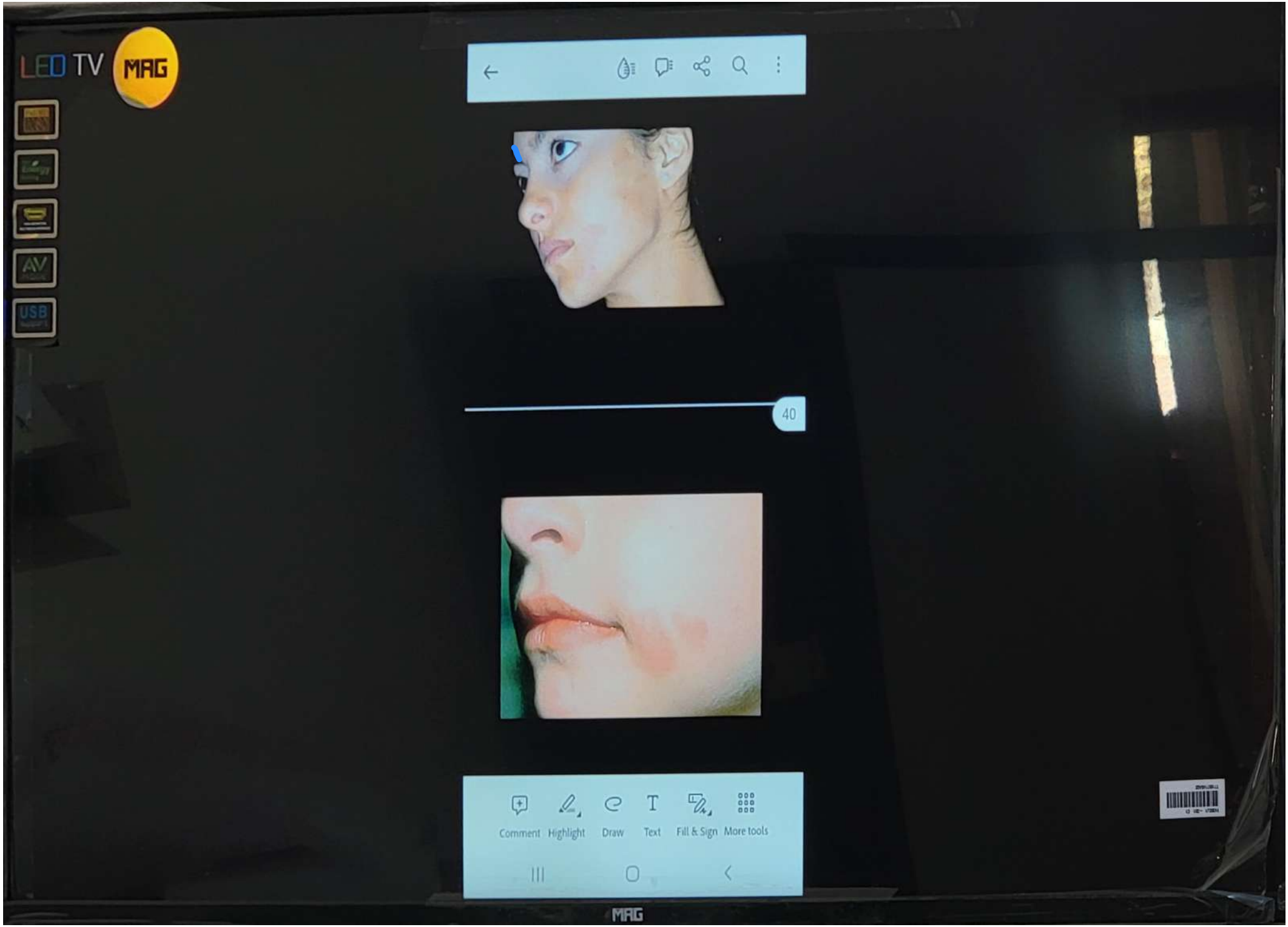
LED TV
MAG
AV
USB
40
Comment
Highlight
Draw
Text
Fill & Sign
More tools
MAG

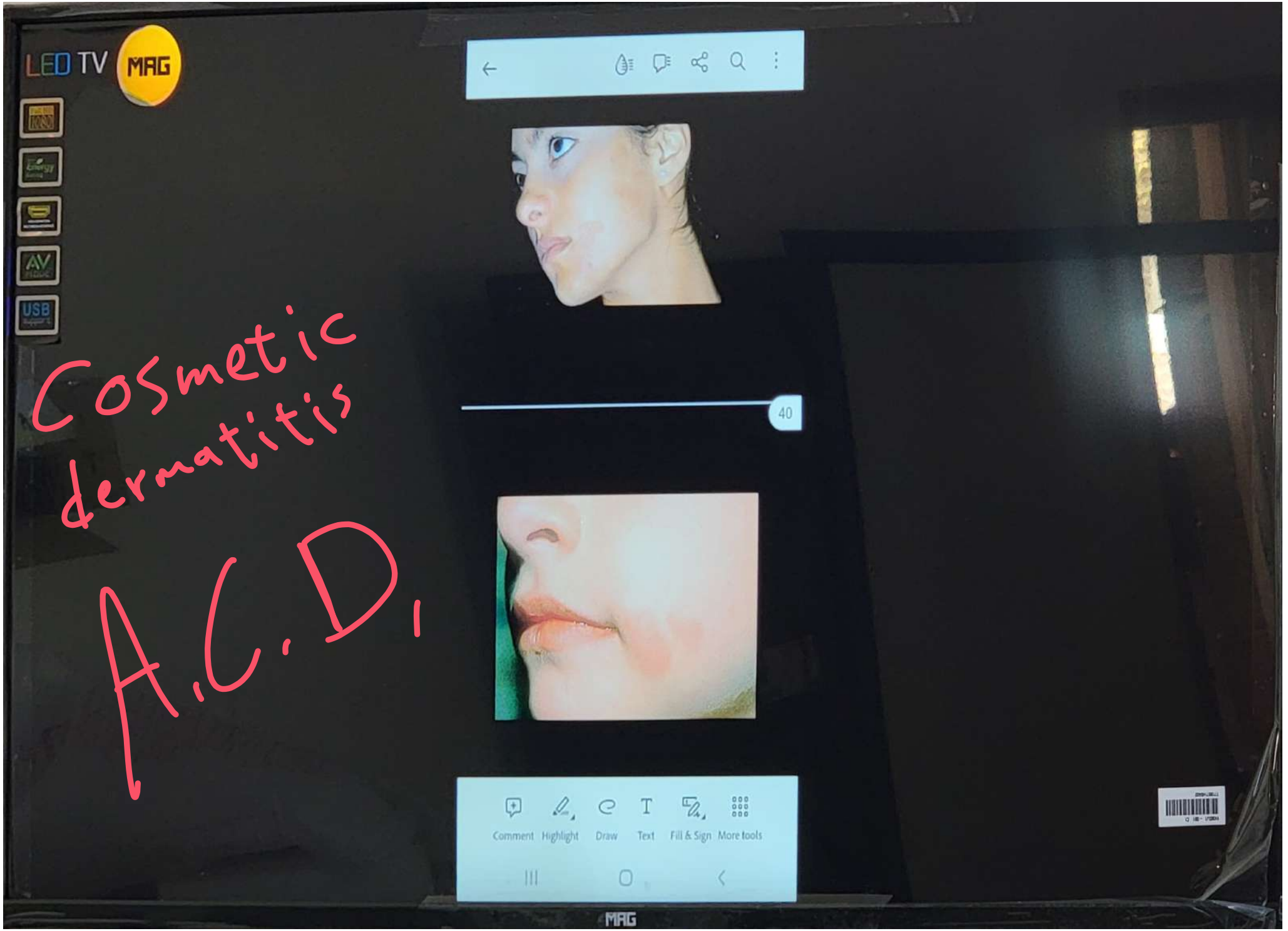
LED TV
MAG
USB
Cosmetic dermatitis
A.C.D.
40
Comment
Highlight
Draw
Text
Fill & Sign
More tools
MAG

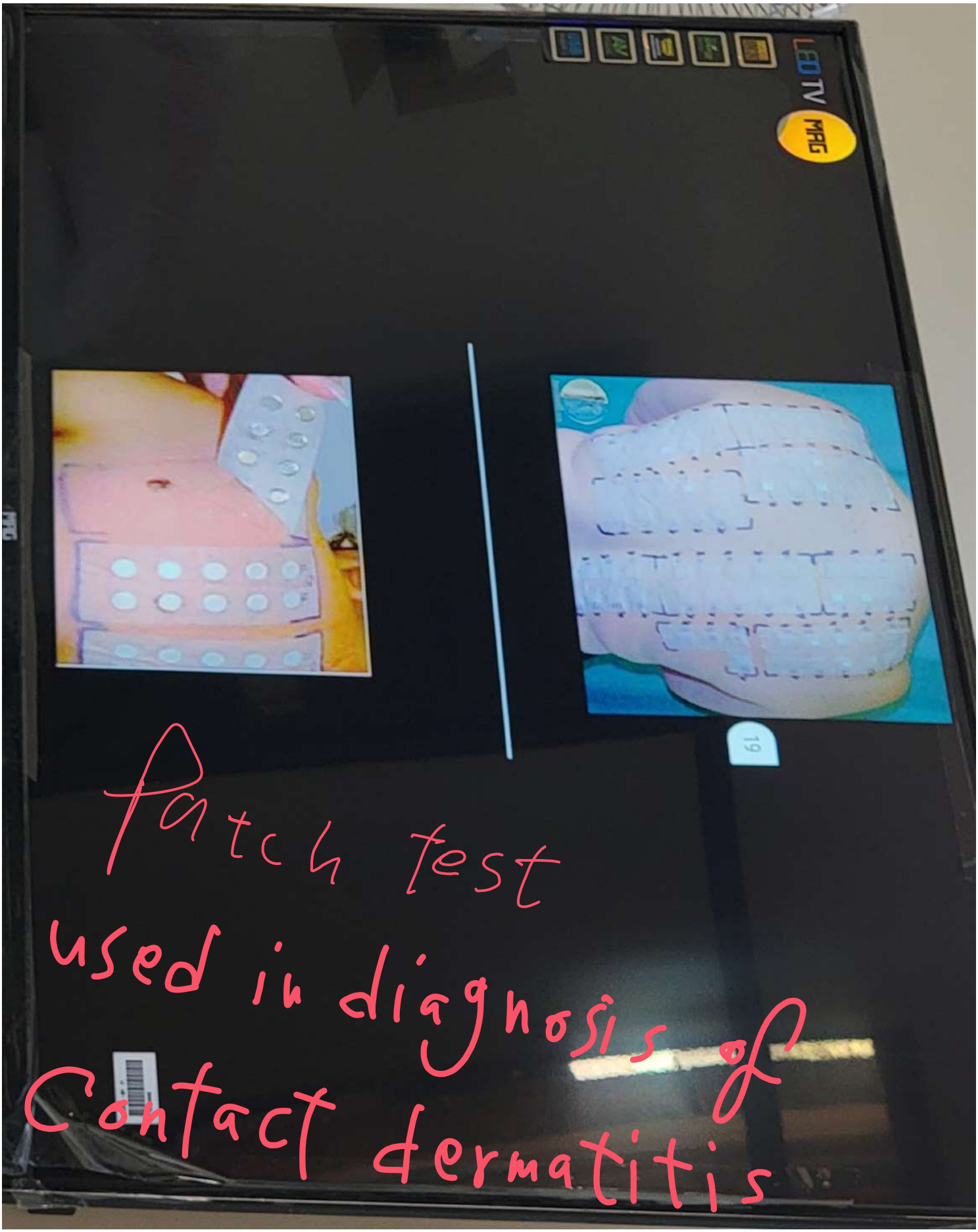
LED TV
MAG
19
Patch test
used in diagnosis of
contact dermatitis

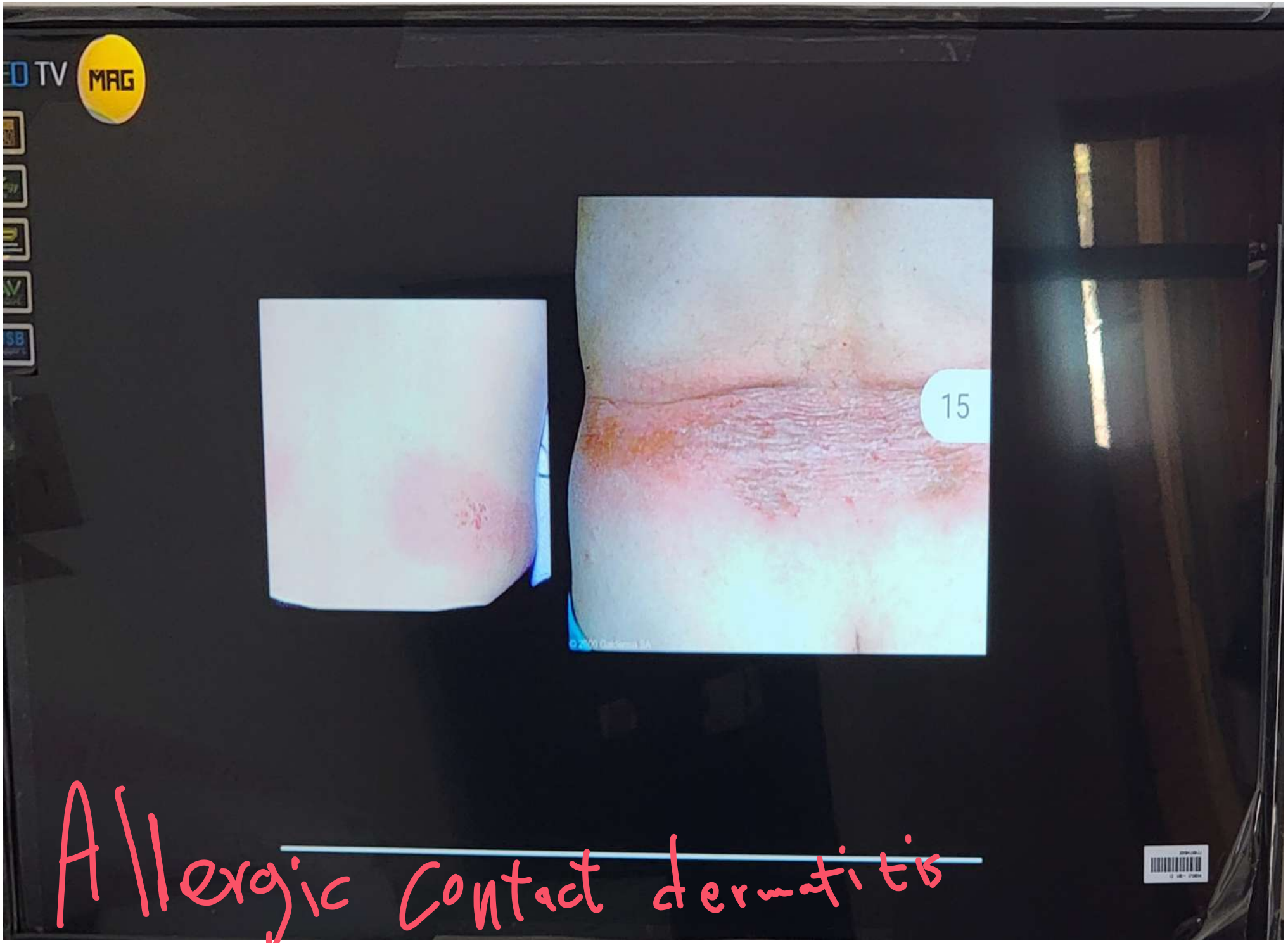

Allergic contact dermatitis

Allergic C.D.

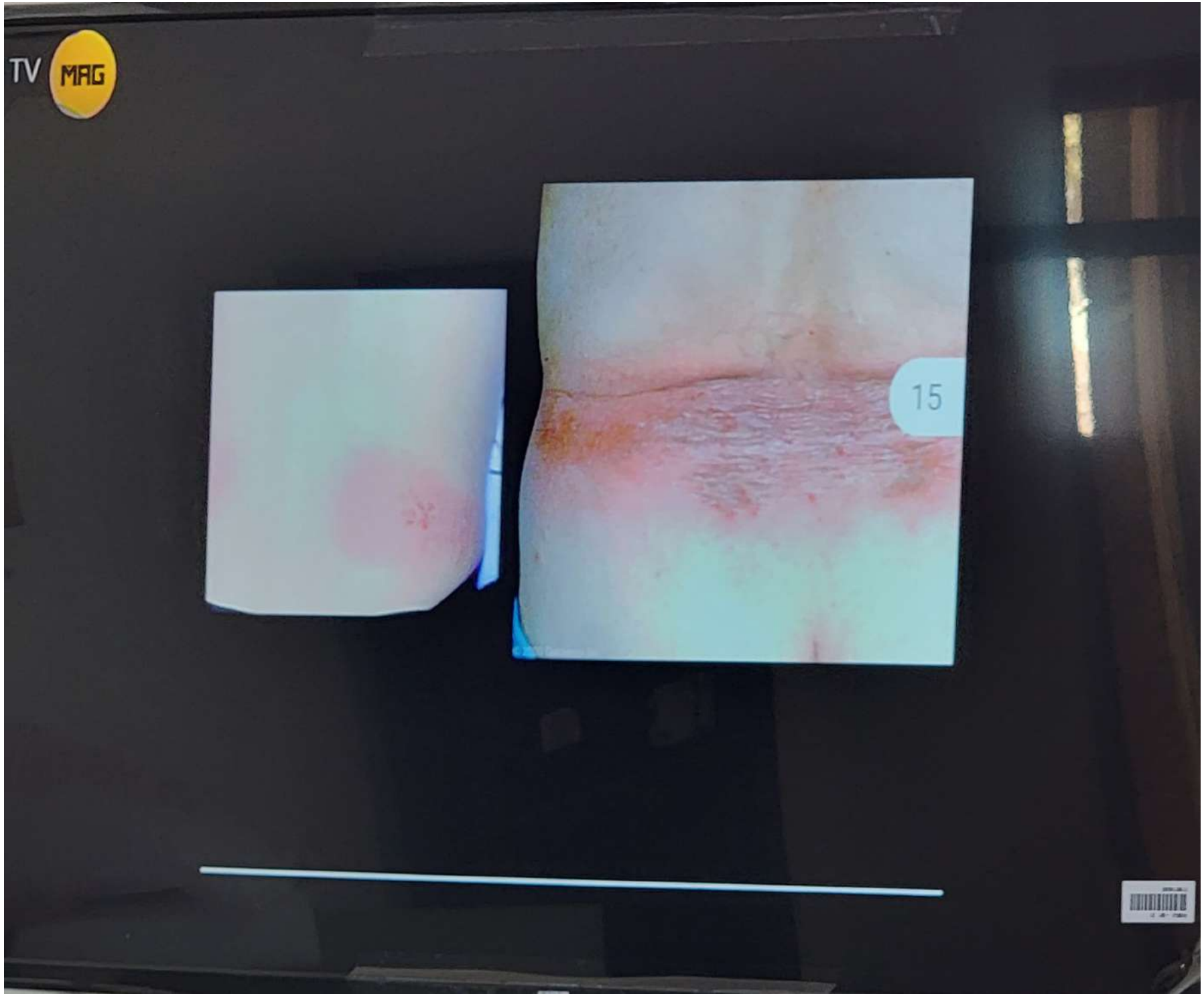
TV
MAG
15

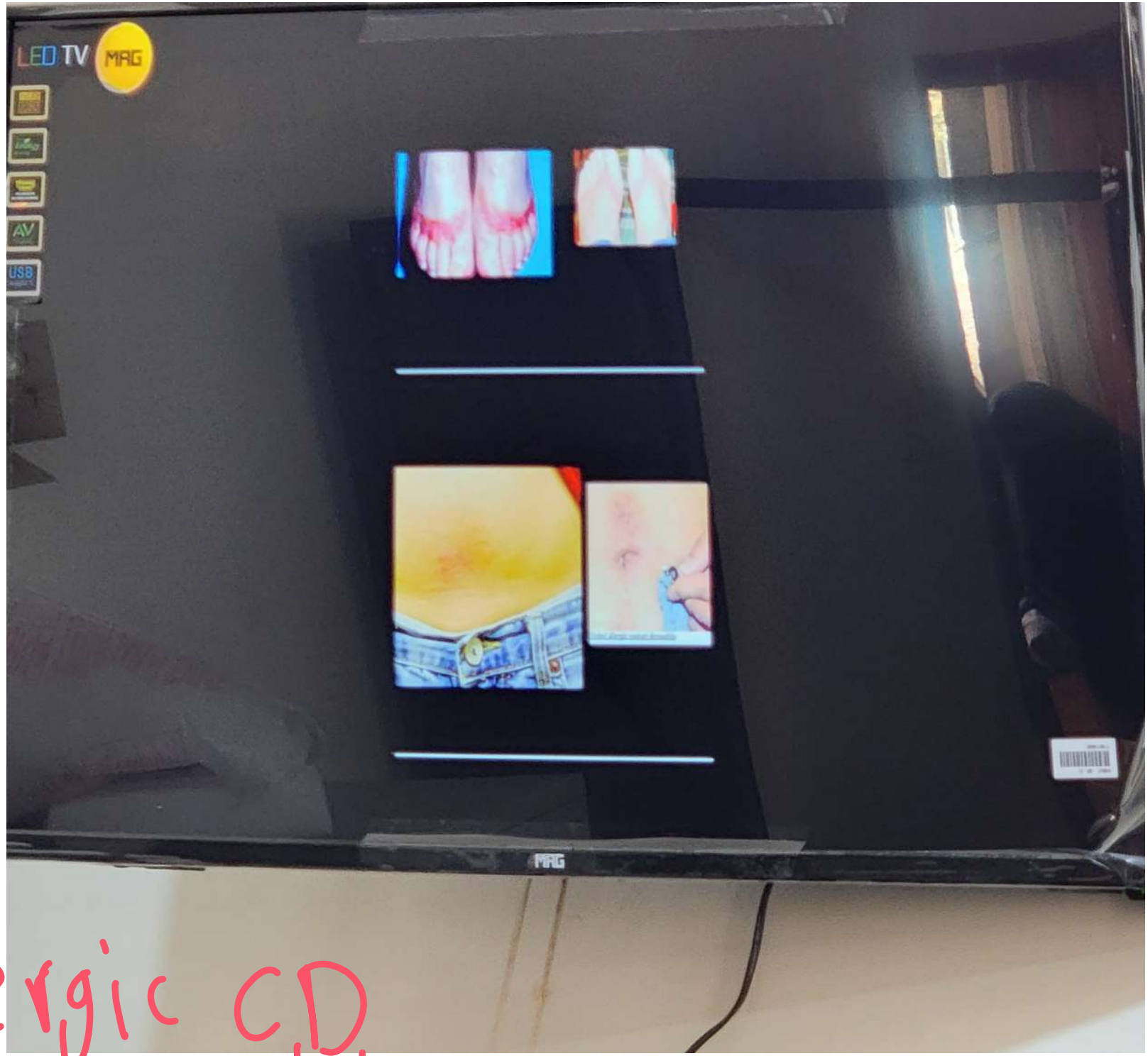

Allergic C.D.

Pityriasis alba

Lichen Simplex Chronicus / Neurodermatitis

Chronic Eczema

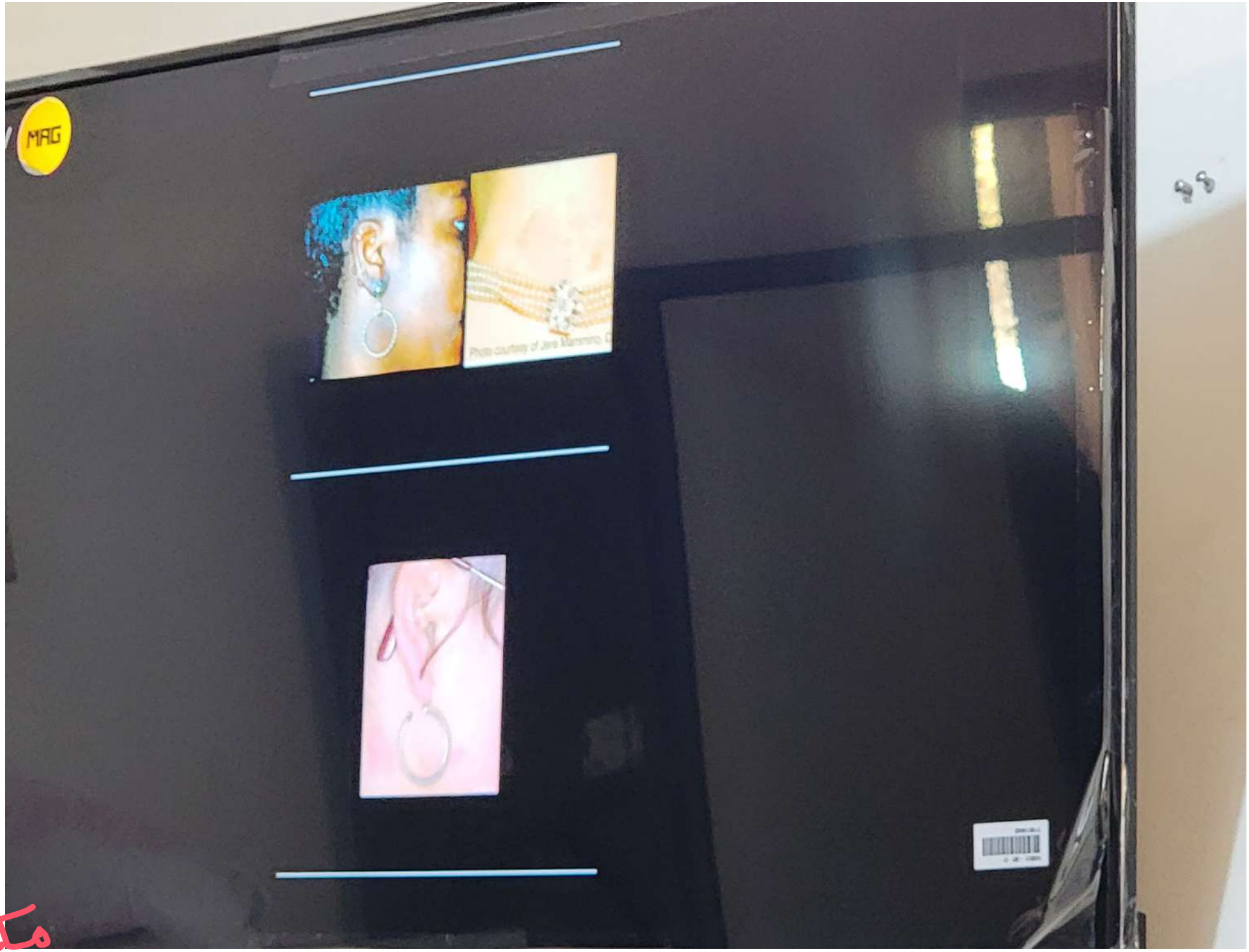

مکرر

MAG
34

LED TV MAG
A
B
C
D
Subacute Eczema
: lichenification
'Chronic ECZema

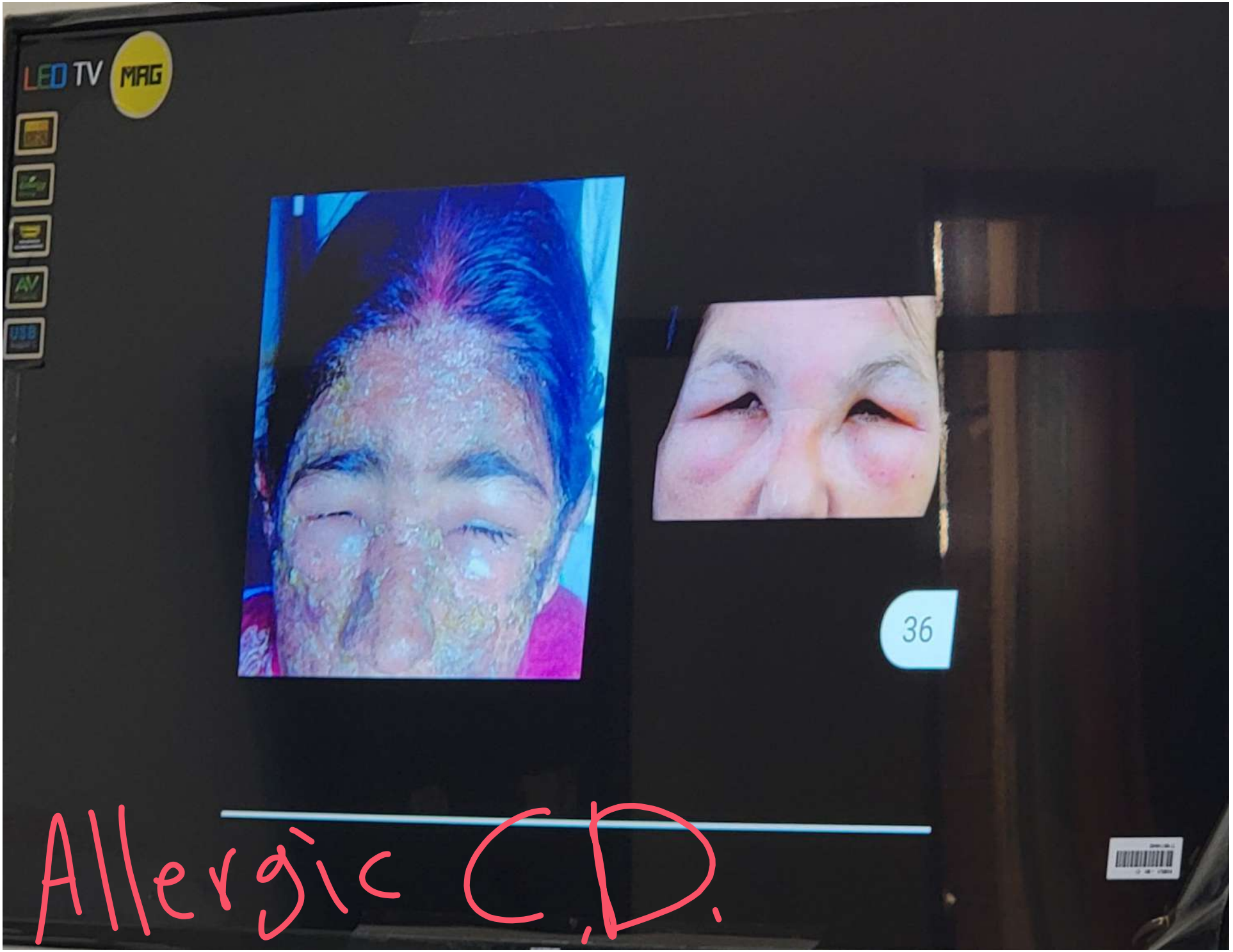
LED TV
MAG
AV
USB
36
Allergic C.D.

LEO TV MAG
Allergic contact dermatitis

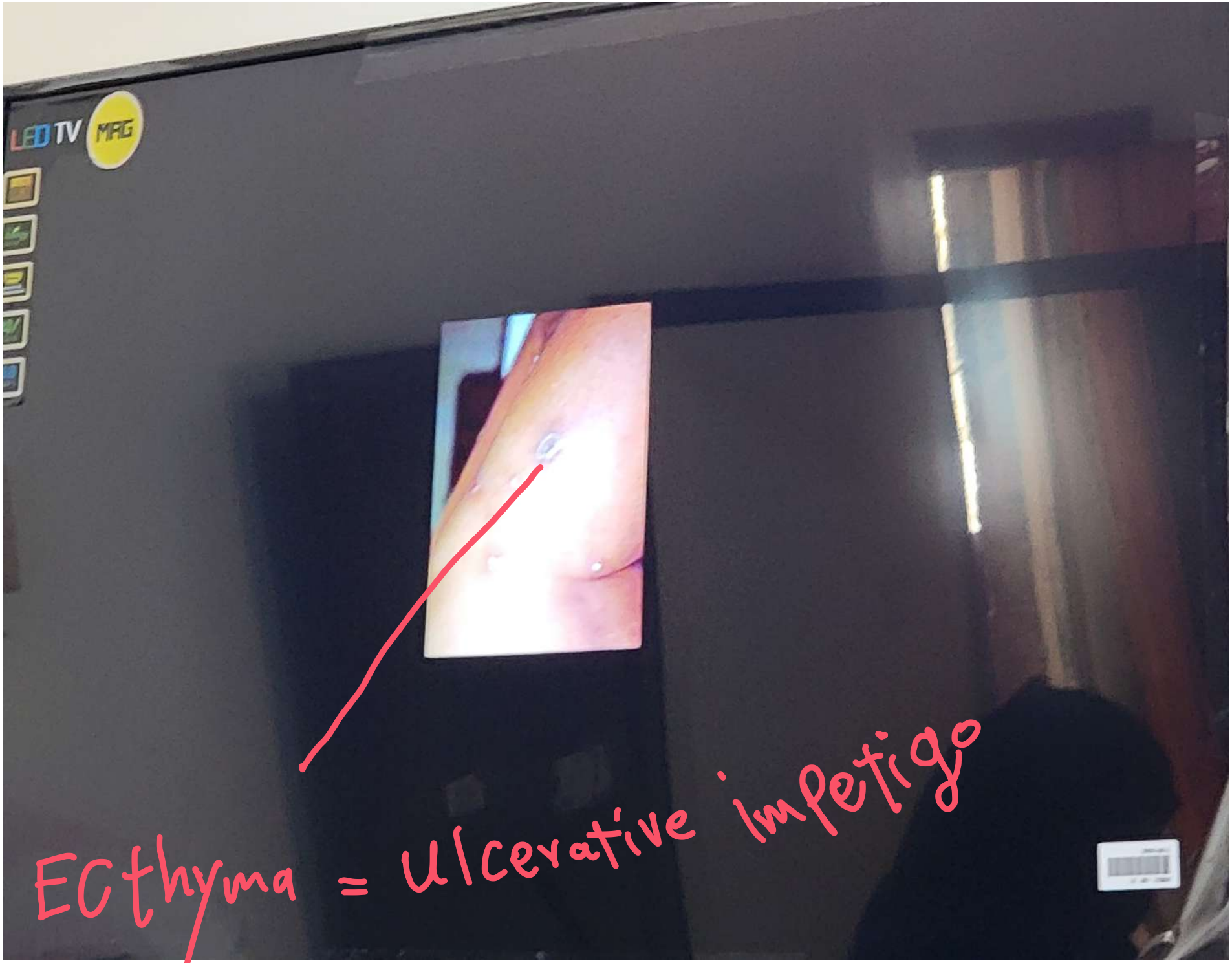
LED TV MRG
Ecthyma = Ulcerative Impetigo

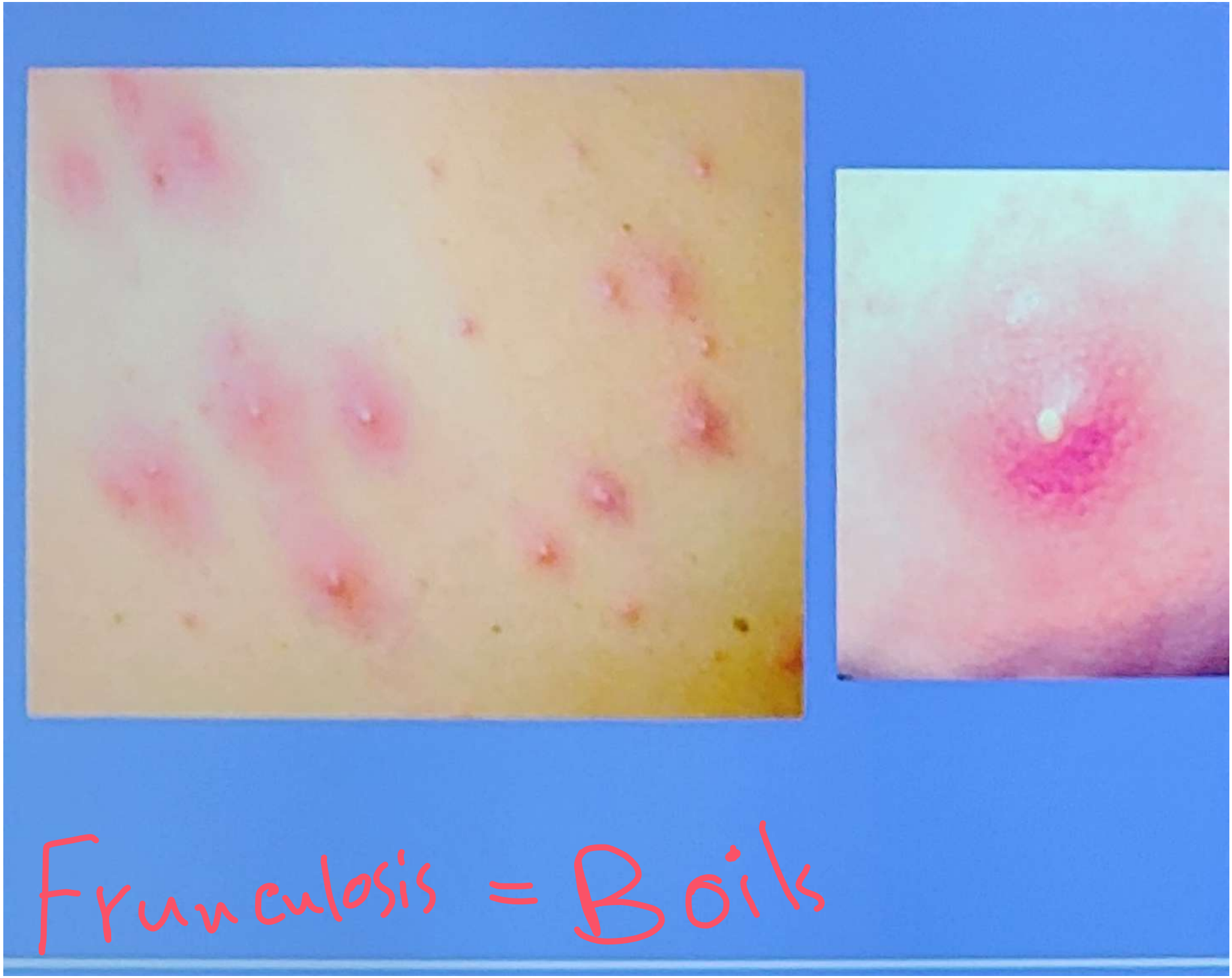
Furunculosis = Boils

- Crust
- Impetigo (non-bullous impetigo)

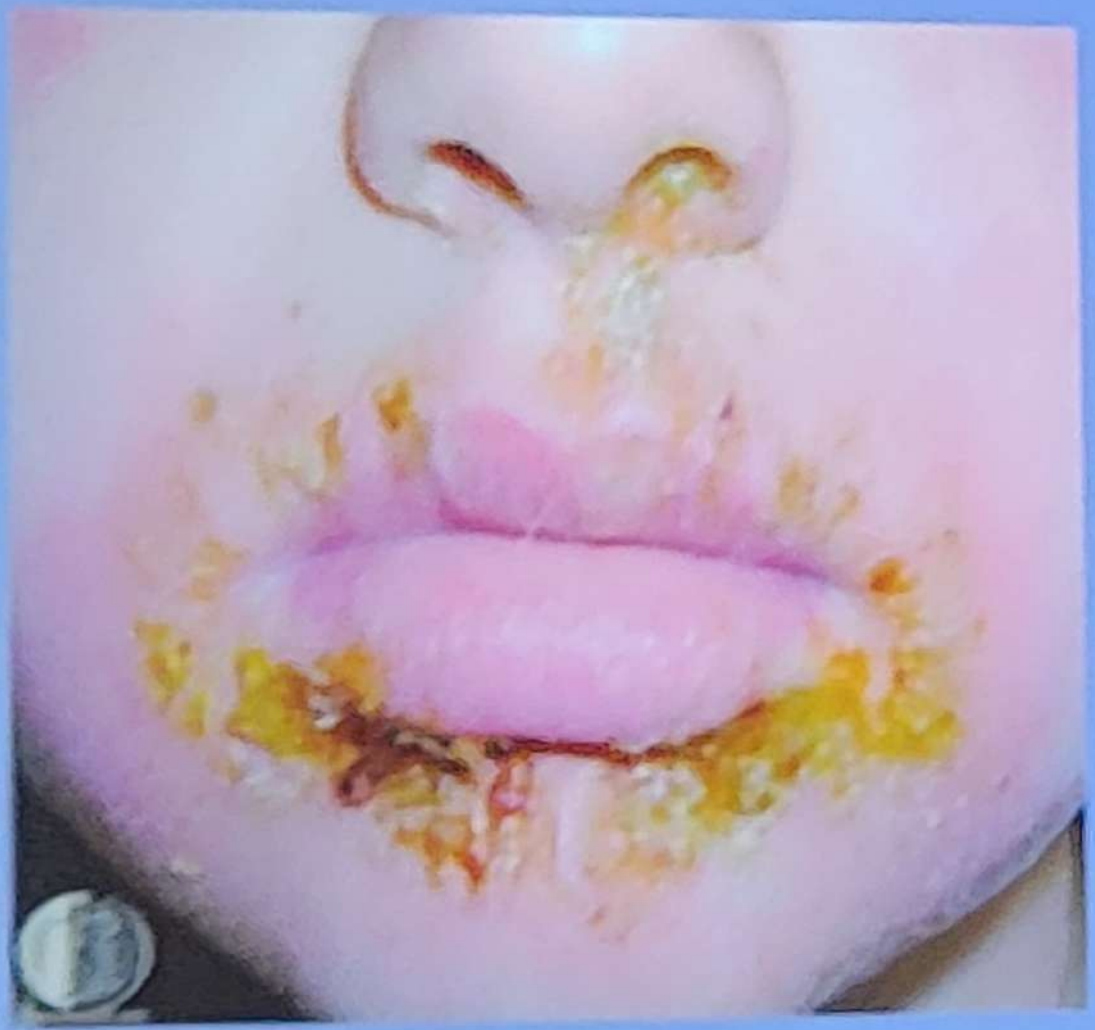

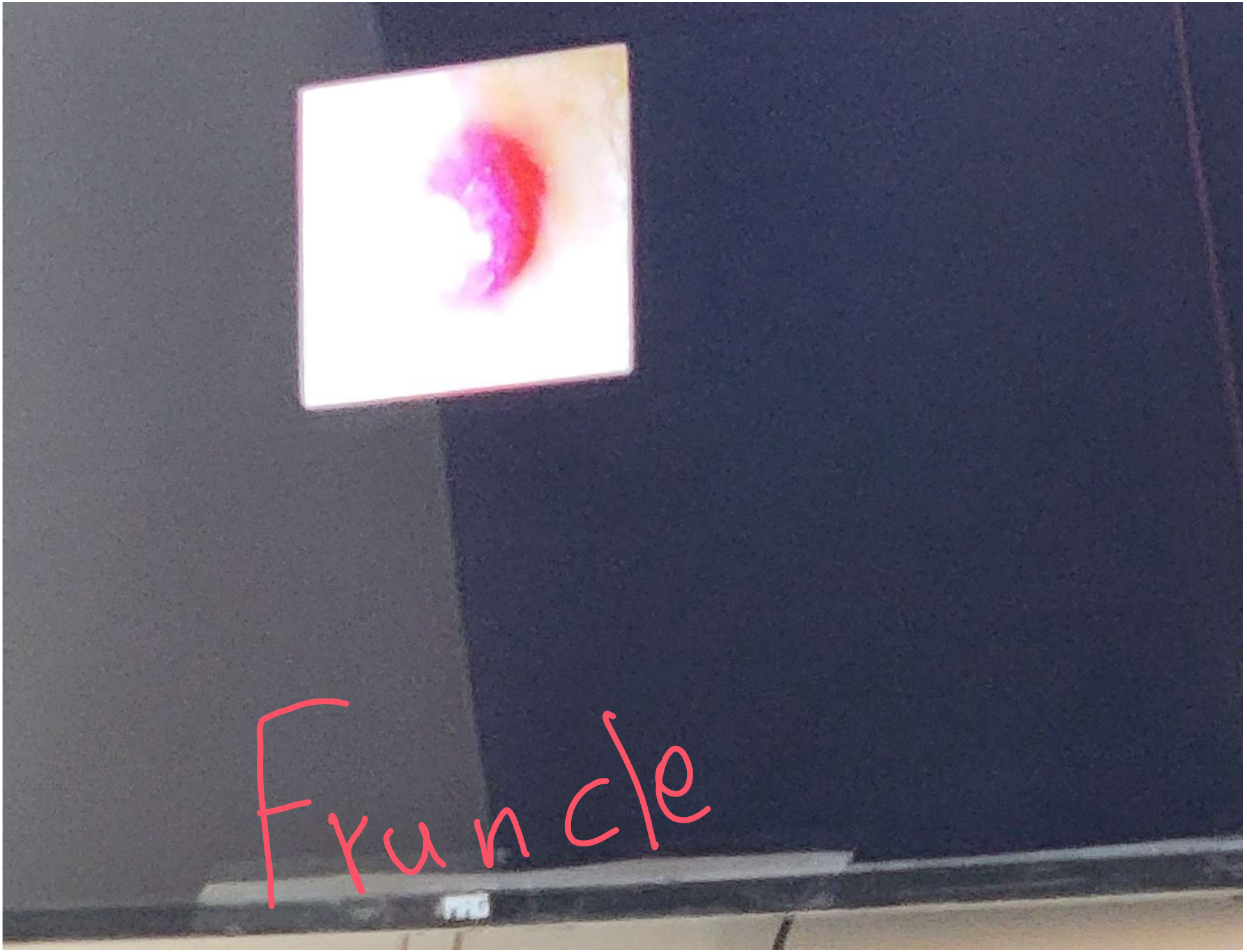
Fruncle

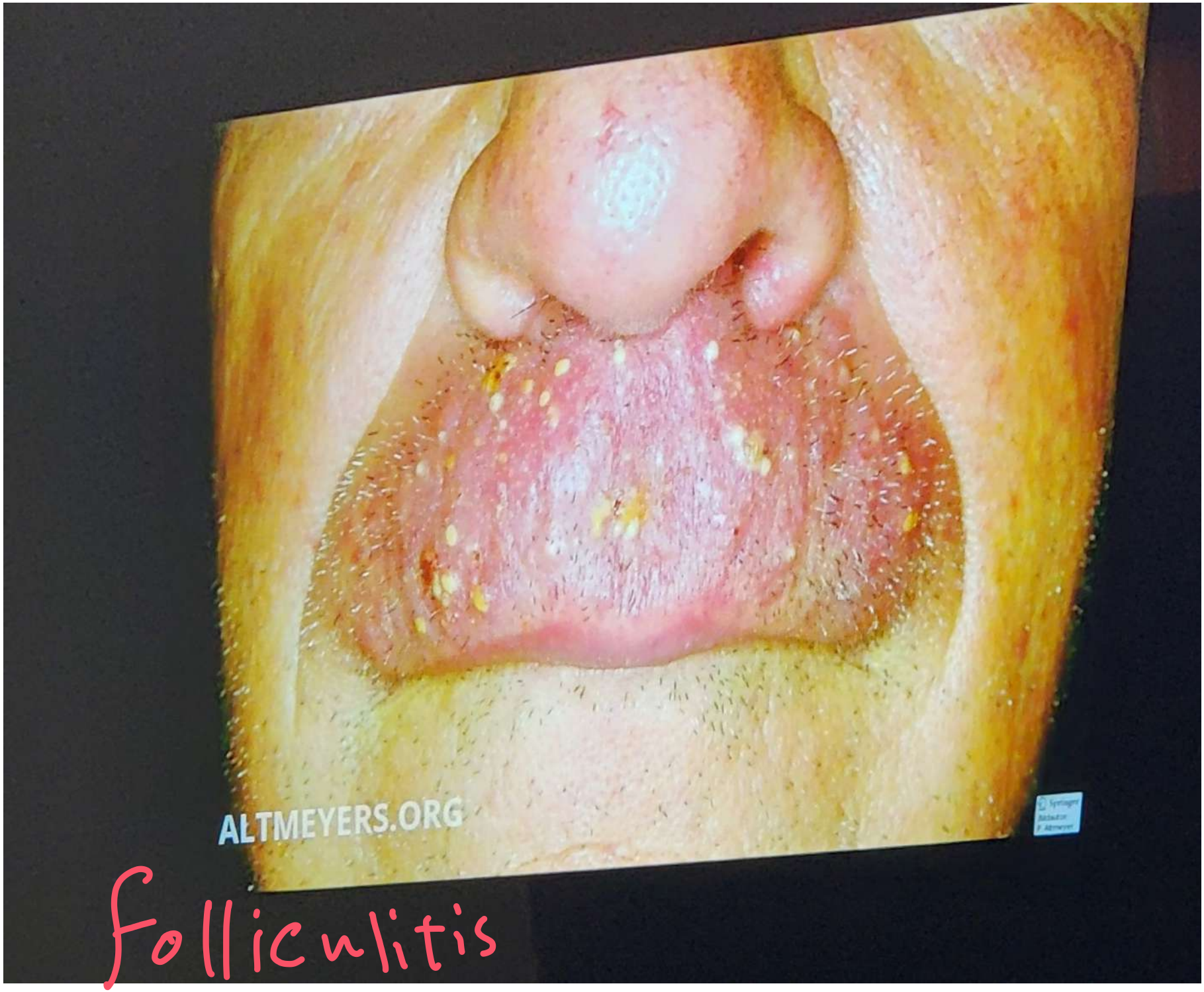

Folliculitis

LED TV
MAG
AV
USB
SCIENCE SOURCE
Erysipelas

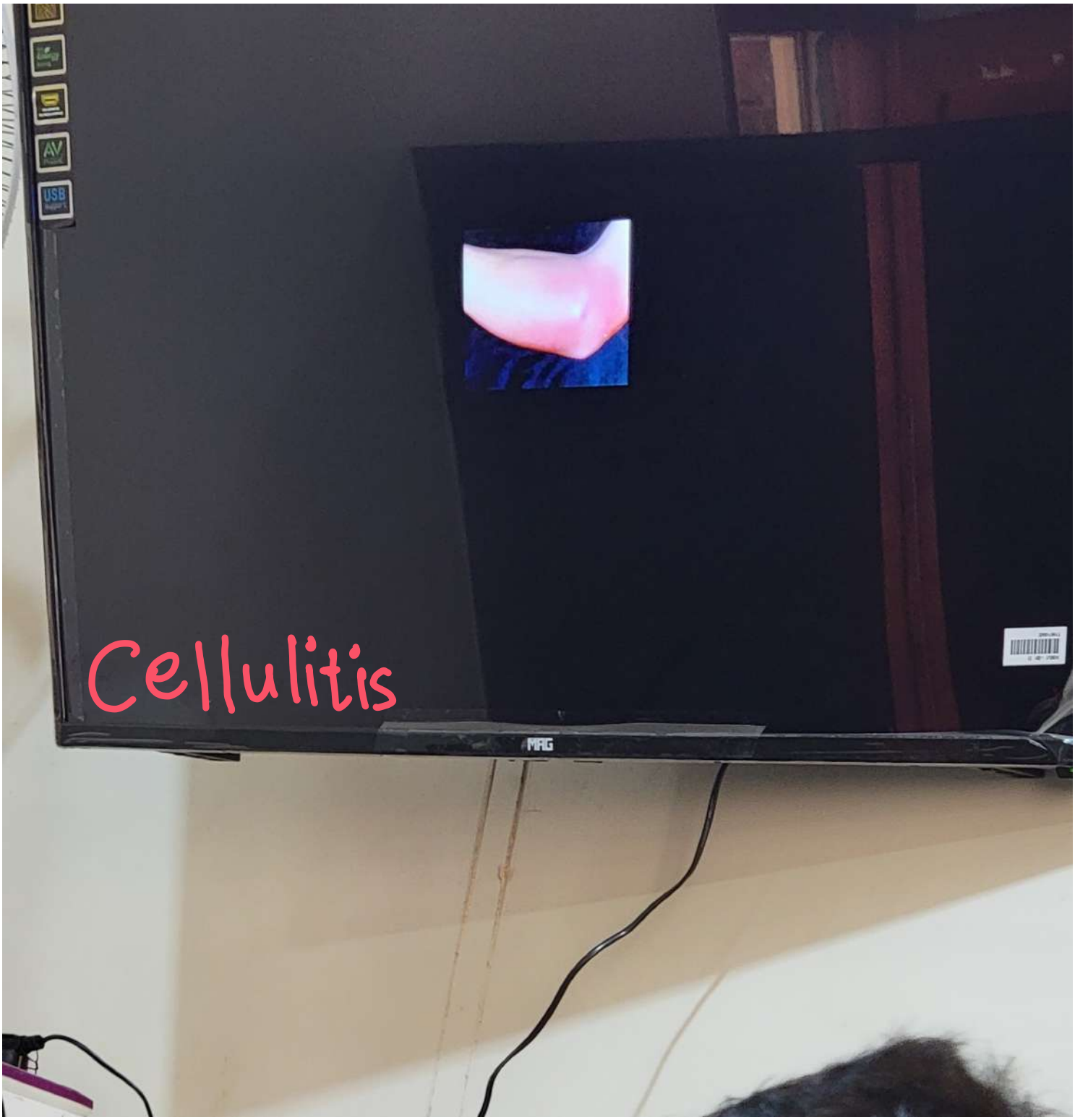
Cellulitis
USB
MAG

ECthyma

Carbuncle

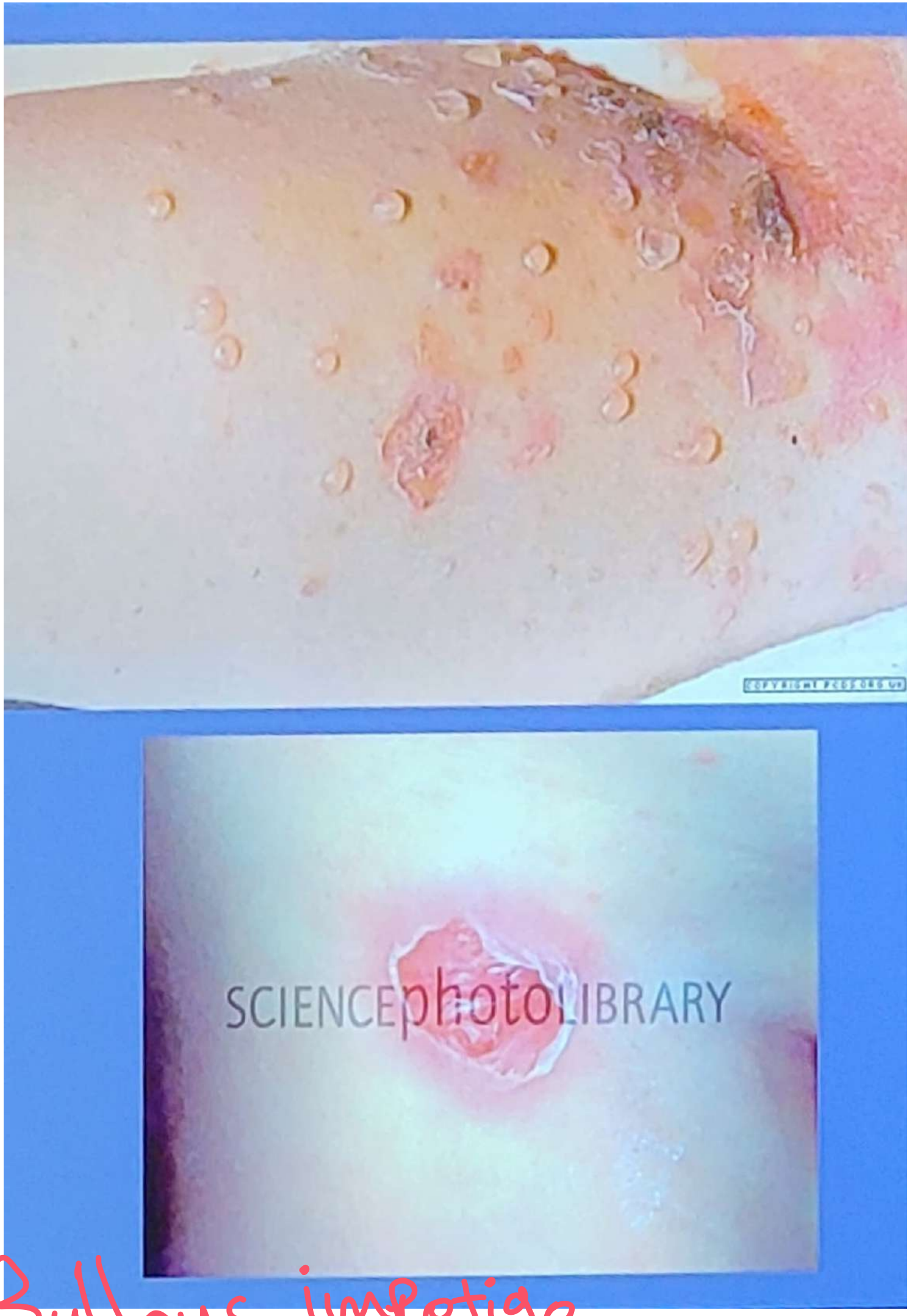

Bullous impetigo

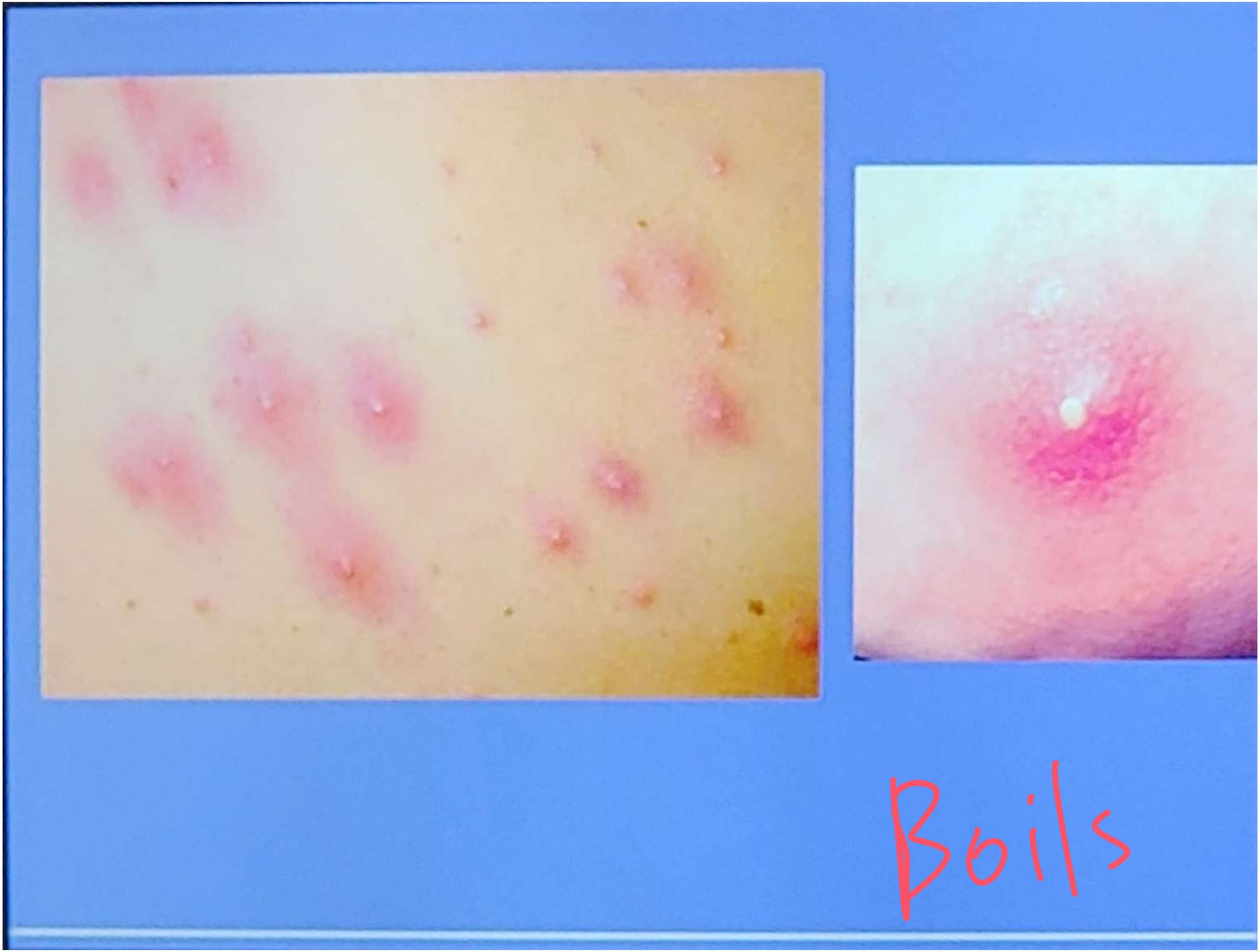
Boils